





LEGRAM - "MEDINST"

माष : २६५८८५००, २६५८८७००, २६५८६६००  
lephones : 26588500, 26588700, 26589900



आखल भारतीय आयुर्वेज्ञान सस्थान  
ALL INDIA INSTITUTE OF MEDICAL SCIENCES  
अन्सारी नगर, नई दिल्ली-११००२६ (भारत)  
ANSARI NAGAR, NEW DELHI - 110029

संदर्भ सं० / Ref. No.....

दिनांक / Date 15/1/26

**ESTIMATE CERTIFICATE**

TO WHOM IT MAY CONCERN

This is to certify that Shri/Ms. DEE PAX Age 64 Gender M

S/o, D/o, W/o Gopi SINGH is getting treatment under OPHTHALMOLOGY Dept.

Vide registration no..... UHID No 164931862

Is suffering from (R) ENUCLEATED (L) RECTIFIED GP D RETINOBLASTOMA

He/she has been advised for surgical items for IAC procedure of 1 cycles for SINGLE regimen and the approximate cost of the total treatment is Rs 101238/-

(in words) Rupees ONE LAKH ONE THOUSAND TWO HUNDRED THIRTY EIGHT

#item-wise break-up of expenditure of the estimate (if applicable) is as below.

1. INJECTION OMNIPAQUE /LOMRON 300mg 50ml	1000RS
2. THREE WAY CONNECTOR (BD) -1	268RS
3. SHORT CONNECTING TUBES WITH 3 WAY-2	120RS
4. LONG CONNECTING TUBES WITH 3 WAY-2	308RS
5. LUER LOCK SYRINGES 10ml/0.1ml-1	43RS
6. MEDICUT 18G/PUNCTURE NEEDLE 18/G21G-1	315RS
7. EXCHANGE GUIDEWIRE (TERMO) 150cm, 32 ANGLED -1	2226RS
8. DOUBLE LARGE BORE Y-CONNRCOR (MERIT)-1	1050RS
9. FEMROL SHEATH (ARROW) 5F x 7.5cm-1	1224RS
10. ENVOY 5F-1	12584RS
11. MARATHON-1 / HEADWAY 23	52700RS
12. INJECTION MELPHALON 50mg/ 2.5ml	2500RS
13. INJECTION TOPOTECAN 2.5mg/ 2.5ml	4000RS
14. INJECTION CARBOPLATIN 150mg/ 15ml	1000R
15. HYBRID MIRAGE	26,900 RS

Note:

- # This Estimate certificate is being issued to avail financial assistance for treatment only.
- # The Cheque is to be issued in favor of "Dr.R.P.Centre, AIIMS, New Delhi
- # AIIMS RAN & HMDG A/C
- # AIIMS PATIENTS TREATMENT A/C
- # AIIMS P.M.O. PATIENTS A/C

(Name & Signature of consultant with Stamp)

*Dr. Shweta Singh*

*Shweta*

डा. भावना चवला / Dr. BHAVNA CHAWLA  
आचार्य मेरु विज्ञान  
Professo of Ophthalmology  
प्रसाद मेरु विज्ञान केंद्र  
Centre for Ophthalmic Sciences  
New Delhi 29

डा० राजेन्द्र प्रसाद

डा० राजेन्द्र प्रसाद नेत्र विज्ञान केन्द्र  
Dr. Rajendra Prasad Centre for Ophthalmic Sciences  
A.I.I.M.S.  
Ansari Nagar, New Delhi-110029

Section .....  
Jr. Resident Dr. Kishan

Consultant Prof. Tanuj Dada Sr. Resident Dr. Shikha  
C.R. No. O.P.D. No. Sp. Clinic No. Ward / Bed No.

230

DR. RAJENDRA PRASAD CENTRE FOR OPHTHALMIC SCIENCES  
UHID:104931862 Date: 12/01/2026 04:37:02 PM  
CR No.:R-001922-26 Ward Name: RPC 2A  
Name: MR. DEEPAK DEEPAK Bed No: 230  
Age: 6 Y 1 M 17 D M Unit In-charge: Dr. Tanuj Dada  
Unit-IV  
S.O: GOPI SINGH ACCOUNTS-21-72192/2025 6 RS. 105  
Address: FIROZABAD UTTAR PRADESH  
Permanent Address

Occupation  
D.A. .... Time .....  
O.D. .... Time .....  
Previous Admission / CR No.  
Admission-Routine / Emergency / EHS / .....

Local Address  
Tele No.

DIAGNOSIS	Primary	2nd	3rd	Code No.
Right Eye — Artificial —	(R) Enucleated	Gp D RB		1) No S2 2) 3)
Left Eye Candiff 4/4 @ SD on At least 4/10 Dig (N)	(L) Leukotated	Gp D RB		1) 2) 3)
Medical / Operation Treatment				

Result : Cured / Relieved / Stationary / Failure

Photographs No.

Histopath Report No.

X-Ray No. 191  
14/1/26

wt-16kg

DR. RAJENDRA PRASAD CENTRE FOR OPHTHALMIC SCIENCES  
 UHID: 104931862 Date: 12/01/2026 04:32:02 PM  
 CR No.: R-001922-26 Ward Name: RPC 2A Bed No: 230  
 Name: MR. DEEPAK DEEPAK  
 Age: 8 Y 1 M 17 D M Unit In-charge: Dr. Tanuj Dada Unit-IV  
 ACCOUNTS-21-72192/202526 RS 105  
 S.O. GOPI SINGH  
 Address: FIRUZABAD UTTAR PRADESH

नेत्र विज्ञान केन्द्र  
 Centre for Ophthalmic Sciences  
 स्थान, नई दिल्ली- 110029  
 Sciences, New Delhi-110029  
 CONSULTATION RECORD

सेवा Service	वार्ड Ward	बिस्तर Bed	वैवाहिक स्थिति Marital Status	व्यवसाय Occupation	के.पं.सं. C.R. No.
					धर्म Religion
					स्थिति Status

Referred by Dr. SR Ophthalmology Requesting Doctor to Dr. SR PNDU Consultant & Specialty

Findings : Date : 13/1/26

The pt is a 64/M Male RB  
 (R) Brucetol GP D RB  
 (L) Brucetol GP D RB )

planned for (L) IAC Single drug Melphala

has URTE, cough, fever for past 2 days.  
 Sup PCM 250mg give yesterday

~~Kindly~~ MLO Intraocular Chem (RB) CE  
 25/26 Dec 25. Kindly evaluate

Recommendations: the pt & guide for further line of management.

Consultant's S

Verified By  
 Anupama



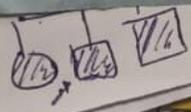

wt-120

4/40 RB (R) emulated gp DRB  
(L) Reactivated gp DRB

Received 17 cycles of chemo, last chemo 25/12/25.

no cough x 2 days  
cold x 2 days  
fever x 1 day (undocumented)

o/c

vitality stable PR, 120/min RR, 28/min SpO<sub>2</sub> 98% - LRA

Chest - B/L A/C ⊕, ecc. conducted sound ⊕

CNS - SIS<sub>2</sub> ⊕

P/A - C9, NT, NOON

CNS - 15/15

wt 13 kg

am

BC

red/s

T

R

Adm

- temp challenge
- Syp PCM (125mg/5ml) 6 mL TDS if temp > 100.1° F
- Syp Mucilan (100mg/5ml) 2.5 mL NS x 5 days
- Syp Augmentin (228mg/5ml) 4 mL TDS x 5 days
- R/V c Reports urgency

WJG

Dec - 2011

Optical review done: Long list for IAC mentioned and advised to give systemic chemo as a bridge.

c/d/w Prof. R. Seth Maam

Wt: 13kg:

- To proceed with 2 # HdCEV as a bridge only.

- To take date for IAC

To take estimate for funds and coordinate with NGOs.

c/l HdCEV protocol

Date for chemo 26/12/25 25/12/25

To do CBC / RFT / UFT / Visual markers  
check labs before chemo.

mentioned  
mic chems

13kg:

6-

Inj. Emoxal 4mg iv push  
Inj. Dexa 4mg iv push

Inj. VCR 0.3mg iv push DI iv over 1h DI  
Inj. CARBOPLATIN 365mg / 200ml NS → DI  
Inj. ETOPOSIDE 155mg / 300ml NS iv over 1h → D2.

↓  
Syp. Emeret 5ml TDS x 3 days.  
Inj. G-CSF 65mcg s-c od x 5 days.

7-N/V: 7/1/2025 . C CBC / REF / UFT .

2/12/25  
11.9 | 12450 / 3.83L  
      | 5260

Sanjano  
SR.

Follow up Visit

19/10/25

Large \* Fibrous mass  
3/4

Previous Treatment:

Treatment

IAC

IVC

Intravitreal chemo

Plaque brachytherapy/EBRT

Photodynamic therapy /Transpupillary thermotherapy



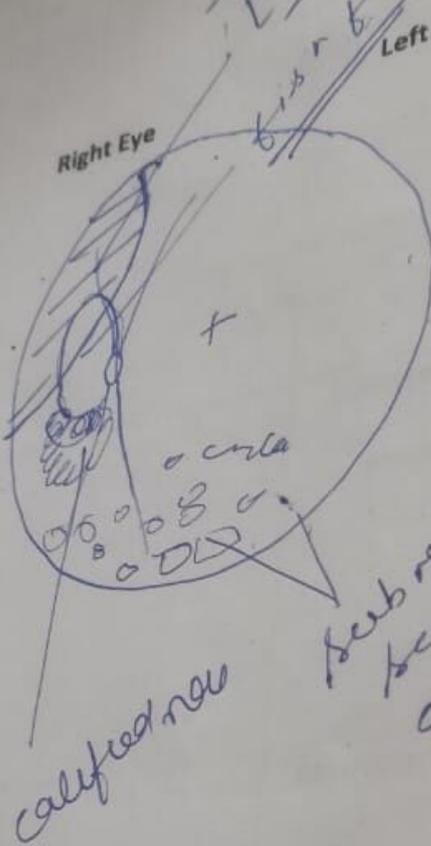

: 4/E

subretinal seeds (+) #

Adv:

⑤ [ca mycin 3710 x 5 days

Up in OPD 43 tomorrow for Bhama mam's opinion for IAC (18/10/25) @ 9am.

cold x 2 days

fever x 1 day (undocumented)

o/a

vital signs stable PR, 110/min RR, 28/min SpO<sub>2</sub>, 98% - URT

Chest - B/L A/C ⊕, etc. conducted sounds ⊕

CNS - S/S ⊕

P/A - Cough, NT, NOCM

CNS - 15/15

wt 13 kg

Adm

- temp choling
- Syp PCM (125mg/5ml) 6 mL TDS if temp > 100.4°F
- Syp Mucilan 2.5 mL NS x 5 days
- Syp Augmentin (228mg/5ml) 4 mL TDS x 5 days
- R/V c Reports urgently

Waqar



(R) group B → group C  
(L) group D

(R) group B → group C

4 # HDCEV

5 # arguments ↓

unstable in April / 2024

for Rt eye:

Triple IAC - (24/1/23)

HRF ⊕

massive choroidal

invasion → 4 # VT

total eye loss done - 16 eyes

(L) group D → regressed lesion in June / 2025

left eye iridectomies (22/10/24)  
phiboculor

↓  
EUA → Dec / 2025 = Reevaluation of  
lesion.

~~left eye (22/10/24)~~

for left eye IAC (currently admitted)

Due to delay in IAC

planned for chemo

Received 1 cycle. HDCEV (25/12/25 -  
26/12/25)

complaints of cough / cough

R) - ⊕ at arguments | Mantax LL  
les reduced

COMPLAINTS WITH DURATION

- 1.
- 2.
- 3.
- 4.
- 5.

RB found on screening at 15 days of age

HISTORY OF PRESENT ILLNESS

The pt was apparently well till 15 days postnatal age when on sibling screening USA found to have a white lesion in (RE).  
 Diagnosed as BL Group D RB. ~~...~~

HISTORY OF PAST ILLNESS

No No

any past illness

① POCT

- 4/8/22  
- 9/8/22

② 706 guided 777 scan (5/8/22)

Pain: 5/10 mm  
Duchin: 900 ms  
RL: 50

③ 706 double drug  
+H

HISTORY OF PREVIOUS OPERATION

(spasm of admission)

④ 777 augmentation scan (10/9/22)

Pain: 4/10 mm  
Duchin: 900 ms  
RL: 50ms

No (RE) Enucleation  
(2/4/22) + 1<sup>o</sup> Inplant

⑤ SPA topk (29/4/22)  
M+T+H

Dr Loni

⑥ Enucleation + 1<sup>o</sup> Inplant  
(2/4/22)

on chop: 10 mm  
Inplant: 22 mm

⑦ Percutaneous topk (8/10/21)

OTHER RELEVANT HISTORY

No known food  
or drug allergy

MPC: Maria Chonida  
Intoxin ②

⑧ plaque biopsies advised  
but cancelled after receiving scan

ONCA + free  
PISA NOMO

⑨ Intraorbital topk (22/10/21)

last EOA (17/12/21)

activated with food  
advised (cosplay) scans  
↳ then IAC



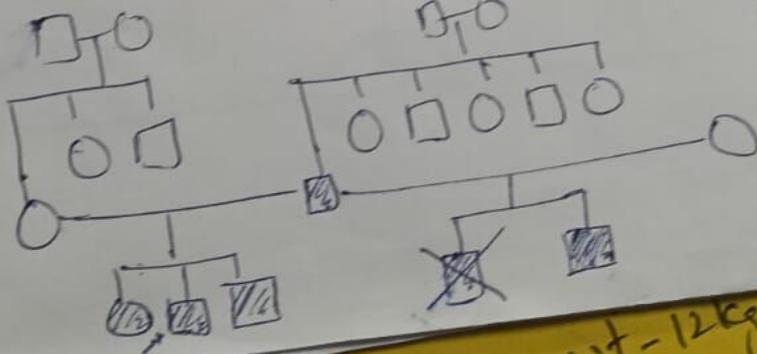

wt - 12kg

9yr 2yrs



**GENERAL EXAMINATION**

**RIGHT**

**LEFT**

**OCULUS**

Shape

Position

Movements

Tests

Emergence

**LIDS**

Position

Palpebral aperture

Conjunctival membranes, Skin

Lashes, Cilia

Angles, Canthi

**TEAR DRAINAGE SYSTEM**

Lacrimal puncta, Lac. Sac :

Meib. Gland

External nasal check up

**CONJUNCTIVA**

Discharge, congestion.

Follicles

Scars

Bulbar

Palpebral

Fornices

Plica semilunaris

Caruncle

F.B.

↓  
Artificial eye

↓  
No ptosis / ectropion  
entropion / anisotropia

Well apposed

↓  
Artificial

(N)

Anis



No ptosis / ectropion  
entropion / anisotropia

Well apposed

No discharge / conjunctivitis  
follicles / scars

↓  
Well

No FB

TREATMENT SHEET

Signature & Date

12/1/26

1 Wagon  
2 Parental informed consent

3 CBC, LFT, KFT

4 (R) | add mycin (3)  
add cephalosporin (4)

5 (2) add Vigamox (3)

6 (25/26) Cardiff VA -LE → 6/15 @ 5am

7  
NOH

(8) (80) add file - R-04 2272-24  
13/01/26

27/1/26

(9) (157)

Optoc - CP done  
op. 2

subcutaneous  
active #